INNERVATION AND BLOOD SUPPLY



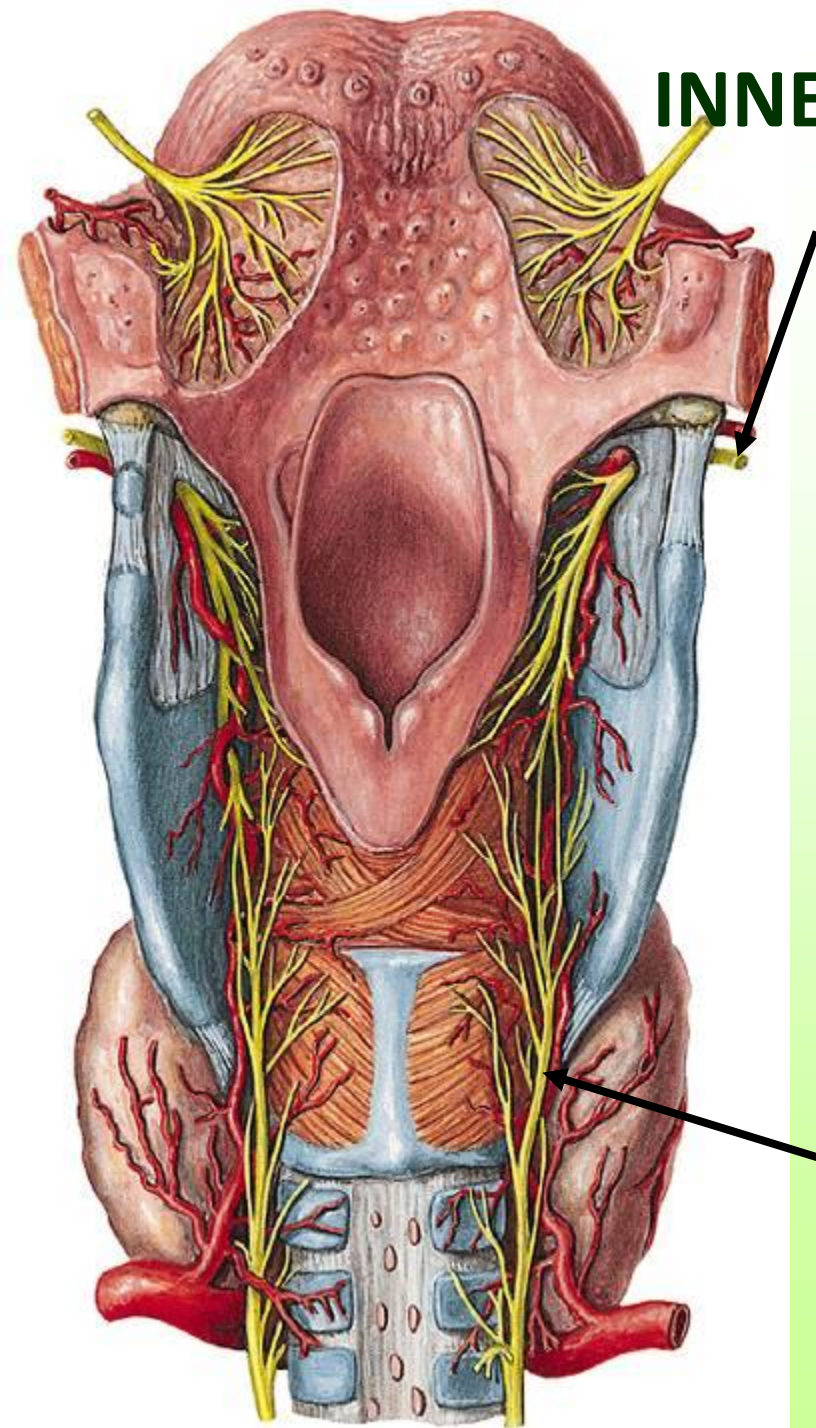

superior laryngeal nerve (CN 10.)

- cricothyroid
- Mucosa above the rima

Superior laryngeal artery **EXTERNAL CAROTID**
(branch of the sup. thyroid)

Inferior laryngeal artery **SUBCLAVIAN**
(branch of the inf. thyroid)

inferior (recurrent) laryngeal nerve (CN 10.)

- all internal muscles
- Mucosa below the rima

INNERVATION OF THE LARYNGEAL MUSCLES

Superior laryngeal nerve



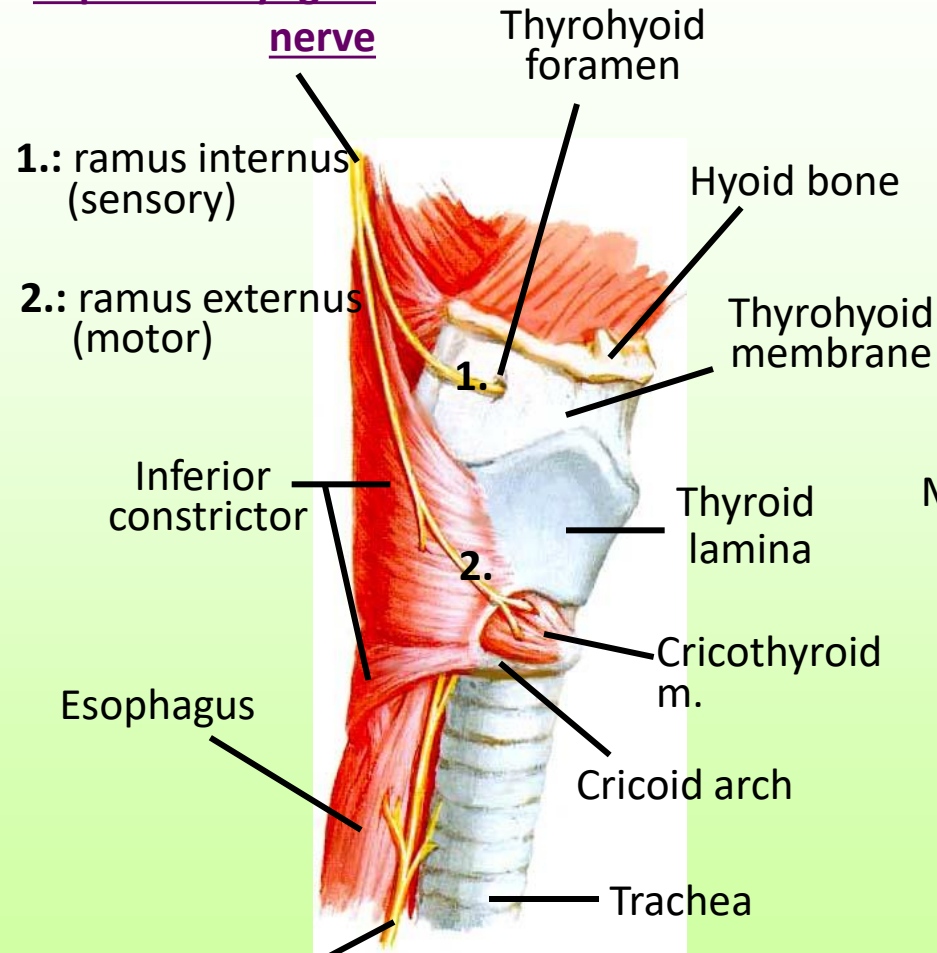

Recurrent laryngeal nerve

Superior laryngeal nerve



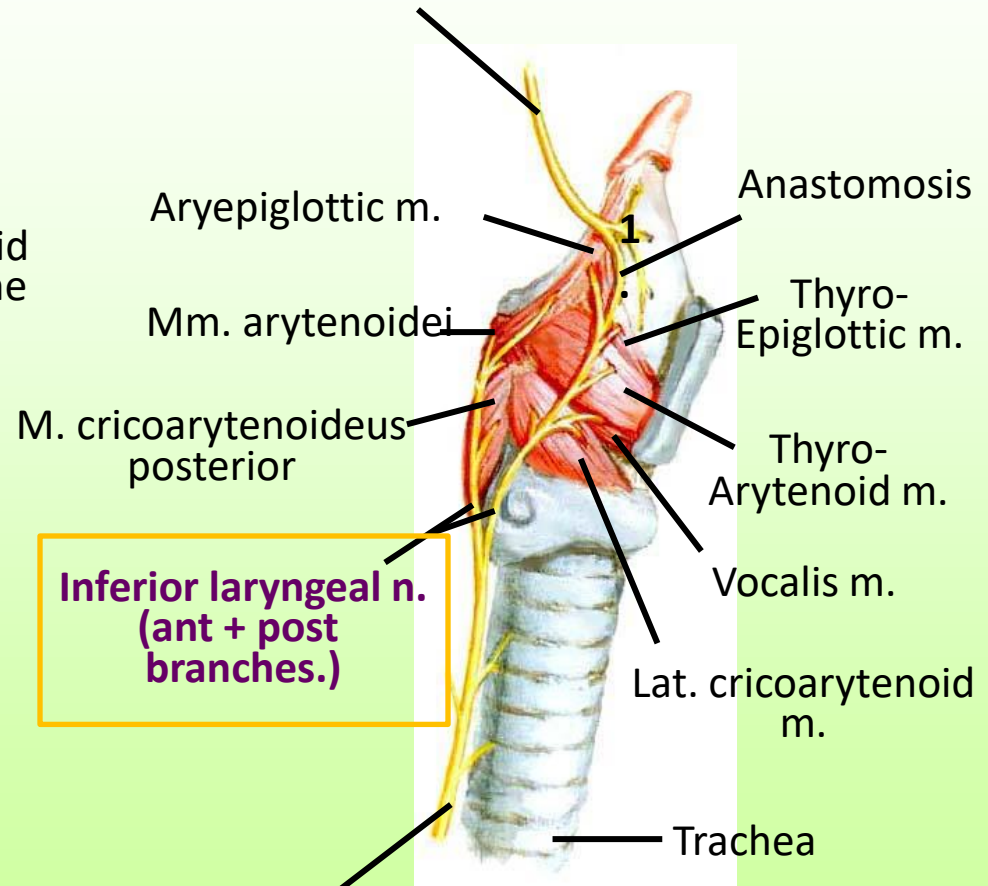

**Inferior laryngeal n.
(ant + post
branches.)**

Recurrent laryngeal nerve